

ECVP/ESVP Summer School in Veterinary Pathology



Marie Curie Training Courses

Summer School 2005 – Marine Mammals Case 1

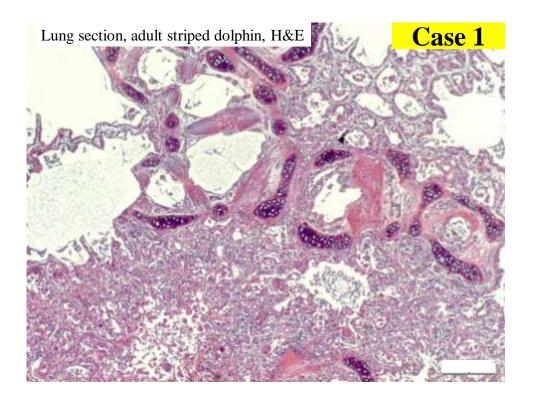

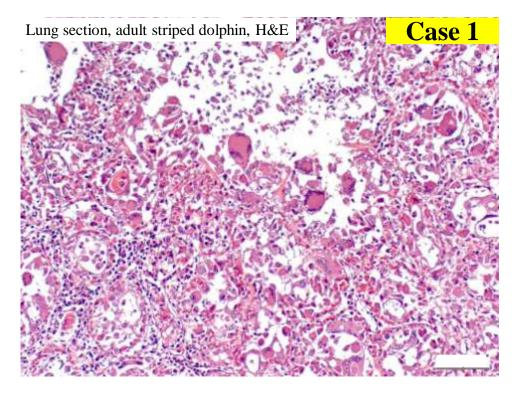

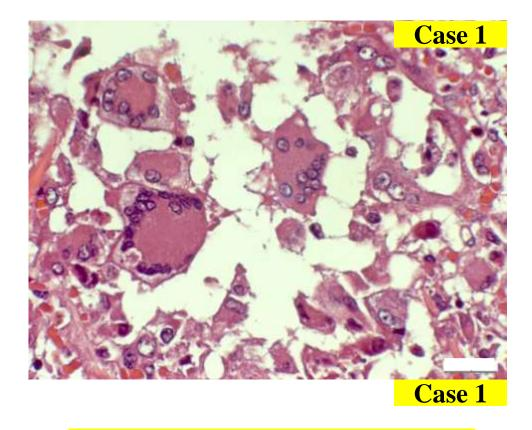

Histopathological Diagnose

- Multifocal, bronchiolo-interstitial Pneumonia
- Syncitial cells in alveolar and bronchiolar spaces
- Nuclear and cytoplasmic eosinophilic inclusions

