

ECVP/ESVP Summer School in Veterinary Pathology



Marie Curie Training Courses

Summer School 2007 - Avian B4

B4. Pigeon.

Organs? Morphologic diagnosis? Special procedure?

B4. Pigeon

021660

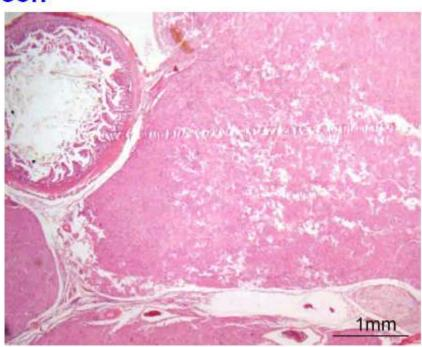

Organs? Keywords? Morphologic diagnosis? Special procedure? **B4. Pigeon** 021660

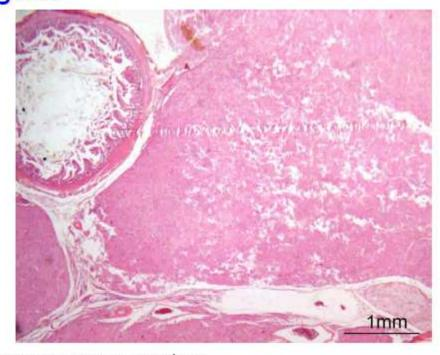

Duodenum, pancreas, mesentery.Enlargement of the mesentery, replacement of the adipose tissue.

B4. Pigeon

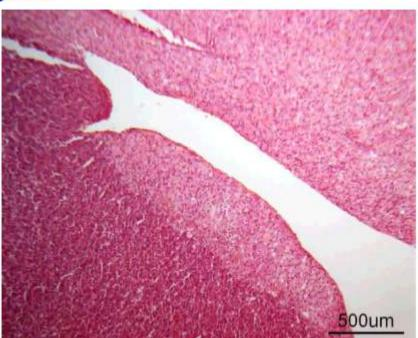

Subtotal replacement of the pancreas by the inflammatory infiltrate.

021660

B4. Pigeon 021660

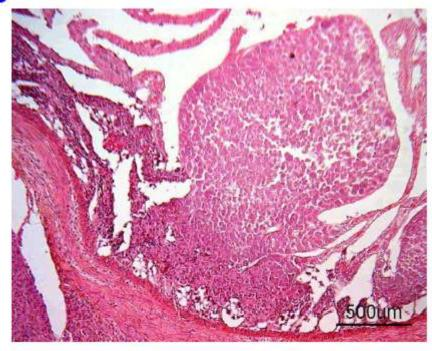

Thickening of the **duodenal mucosa** by the same inflammatory infiltrate as in the mesentery and pancreas.

B4. Pigeon



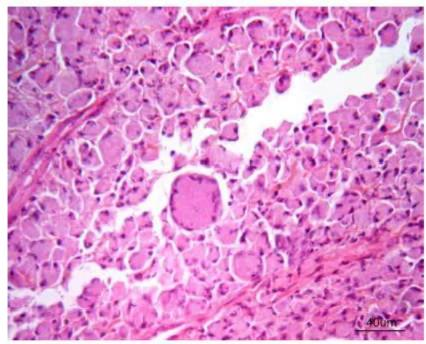

Epithelioid macrophages.

Multinucleate giant cells, Langhans type.

Small amount of lymphocytes. GRANULOMATOUS INFILTRATE.

B4. Pigeon 021660

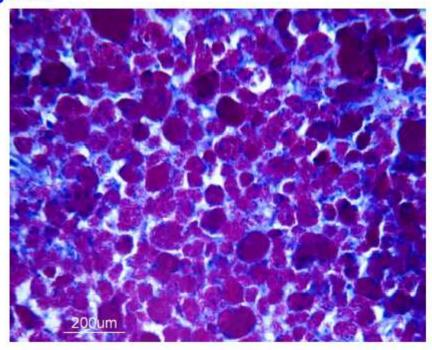

Fite-Farraco stain.

Massive amount of **acid-fast bacilli** within the cytoplasm of macrophages and giant cells.

B4. Pigeon 021660

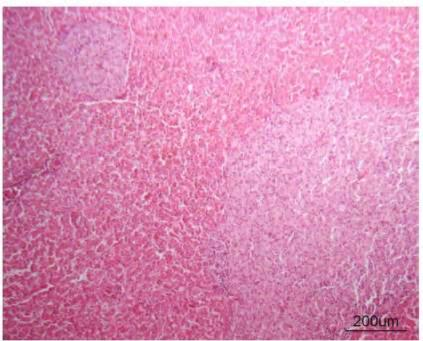

Liver.

Multifocal random **granulomas**, 100 micrometers to 1 mm in diameter.

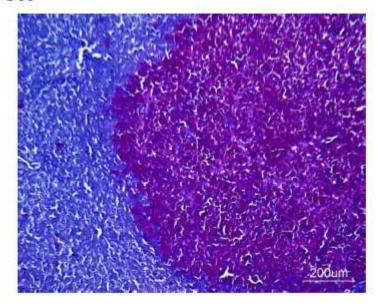

Diffuse severe chronic granulomatous enteritis, pancreatitis and peritonitis with Langhans-type giant cells.

Multifocal marked chronic granulomatous hepatitis.

Note: Mycobacterium avium subsp. silvaticum in pigeons.