

ECVP/ESVP Summer School in Veterinary Pathology



Marie Curie Training Courses

Summer School 2007 - Avian N6

N6. Turkey.

Tissue? Morphologic diagnosis? Etiology?

N6. Turkey

060842B

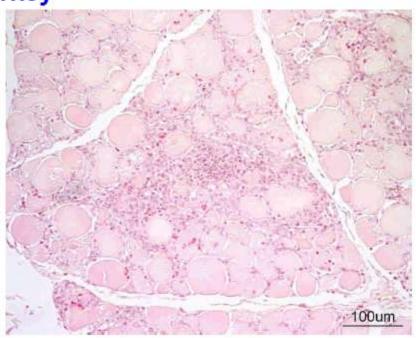

Tissue? Morphologic diagnosis? Etiology. **N6. Turkey** 060842B

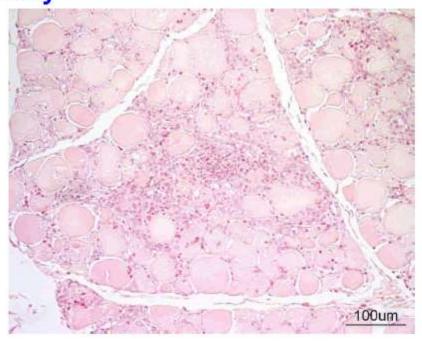

Skeletal muscle.

One sample: unaffected.

The other sample: diffuse lesion.

N6. Turkey

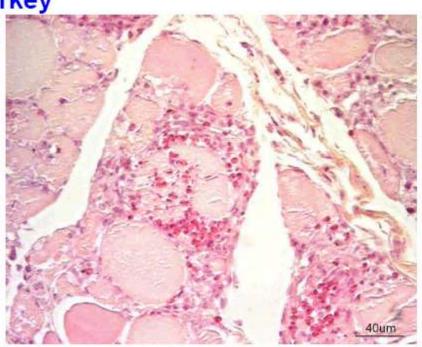

060842B

Myofiber loss.

Loss of cell details, hyperacidophilia, cytoplasmic invasion by heterophils: acute myofiber necrosis.

N6. Turkey

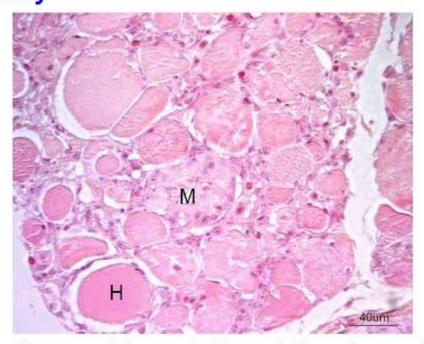

- H- Hyaline fibers: rounded, separated from neighbours, hypereosinophilic.
- M- Loss of cell details, cytoplasmic invasion by macrophages: subacute myofiber necrosis.

N6. Turkey

060842B

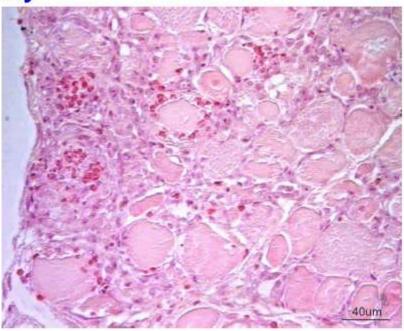

Satellite cell activation, presence of myoblasts (mononucleated, hypochromatic nucleus with a prominent nucleolus): attempt at regeneration.

N6. Turkey

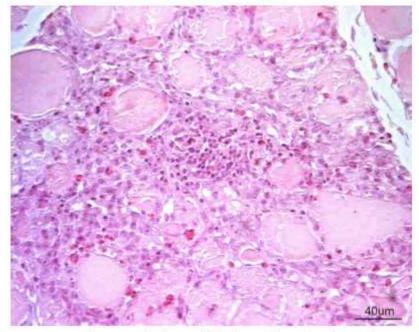

Interstitium: macrophages, heterophils, lymphocytes > oedema.

N6. Turkey/ diagnosis



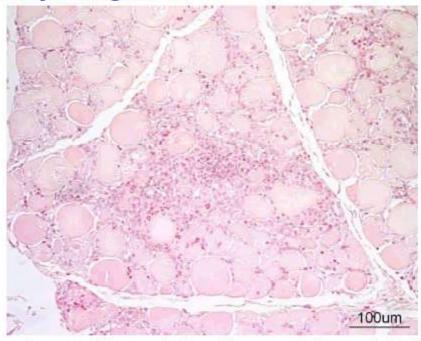

Skeletal muscle, acute diffuse marked myofiber necrosis (myopathy) with macrophage infiltration and satellite cell activation (onset estimated 3 to 5 days before sampling).

Etiology: monensin toxicity.